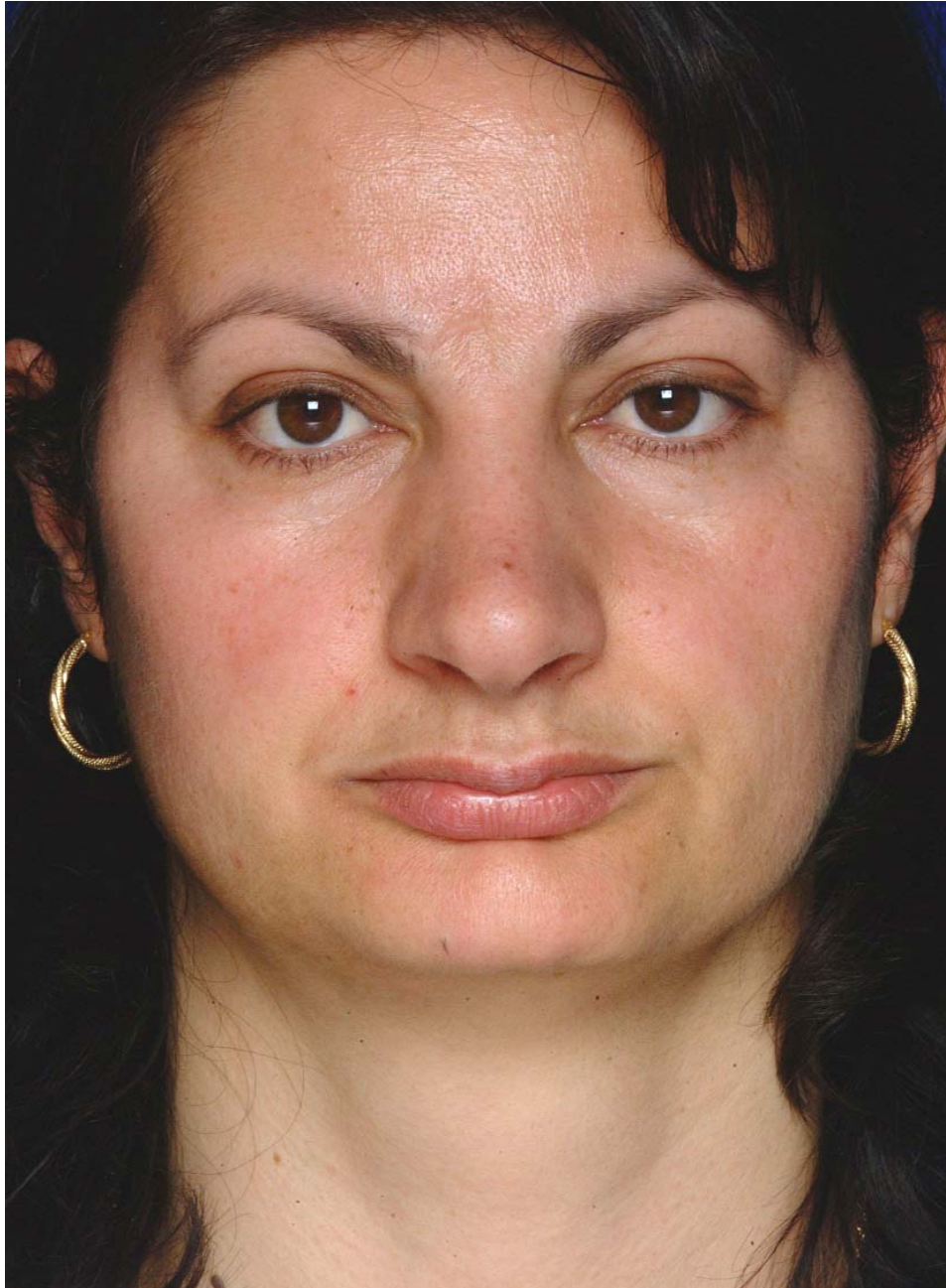
Clinical case n° 5
Fig. 5-01 frontal view



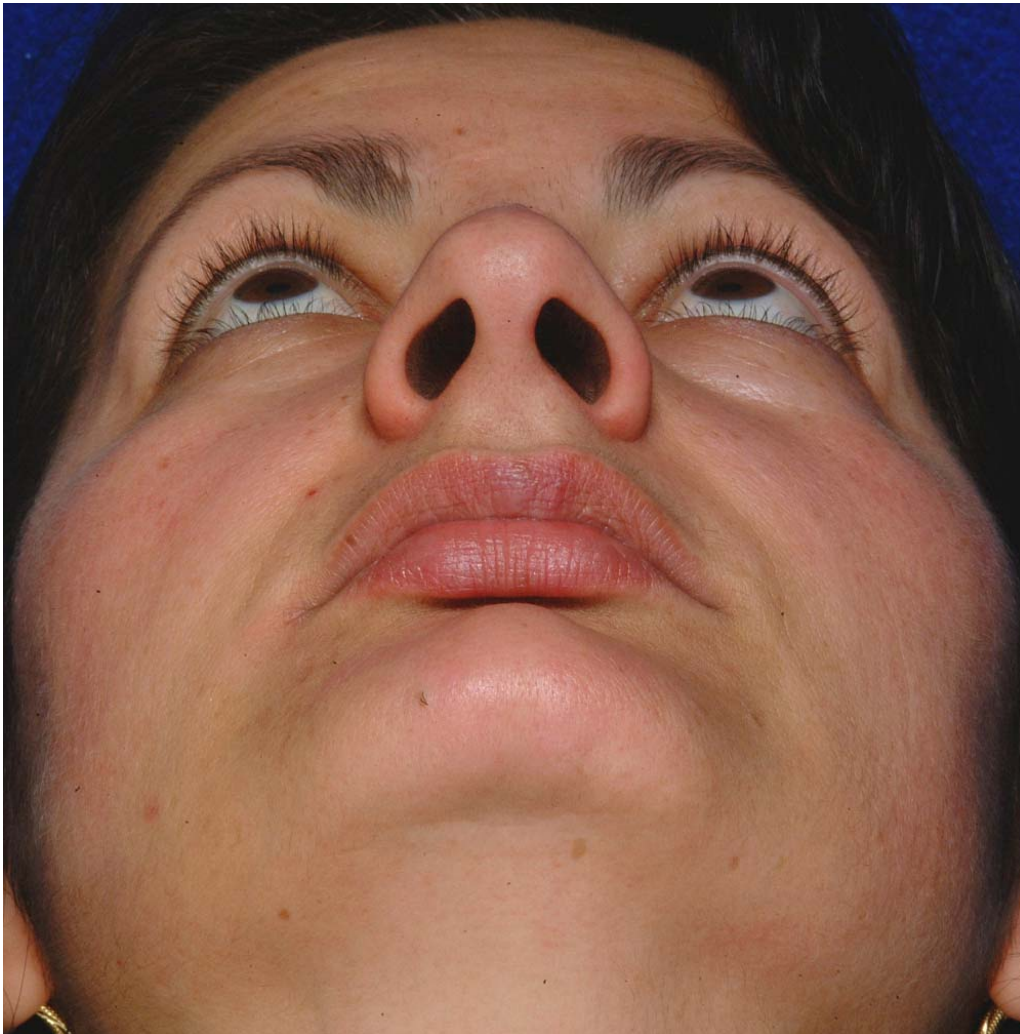

Clinical case n° 5
Fig. 5-02 basal view



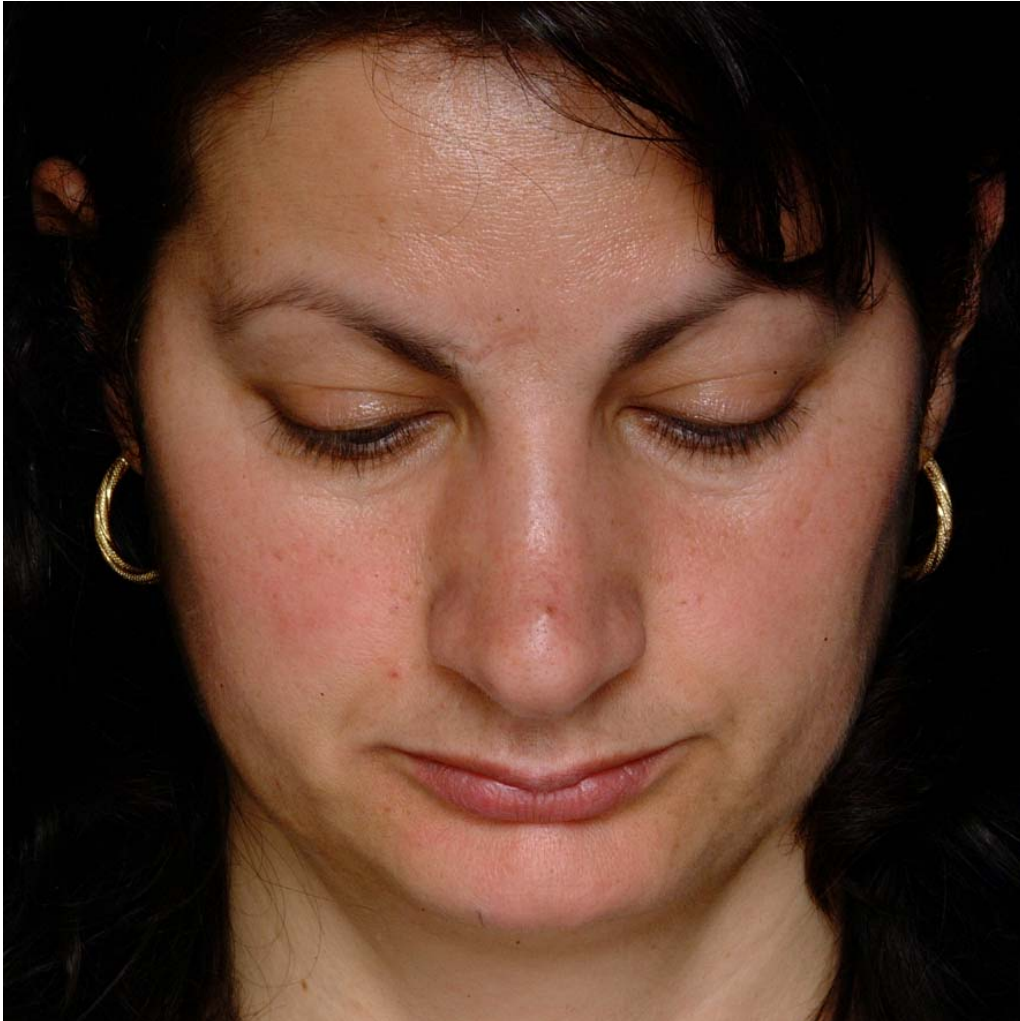

Clinical case n° 5
Fig. 5-03 face down view



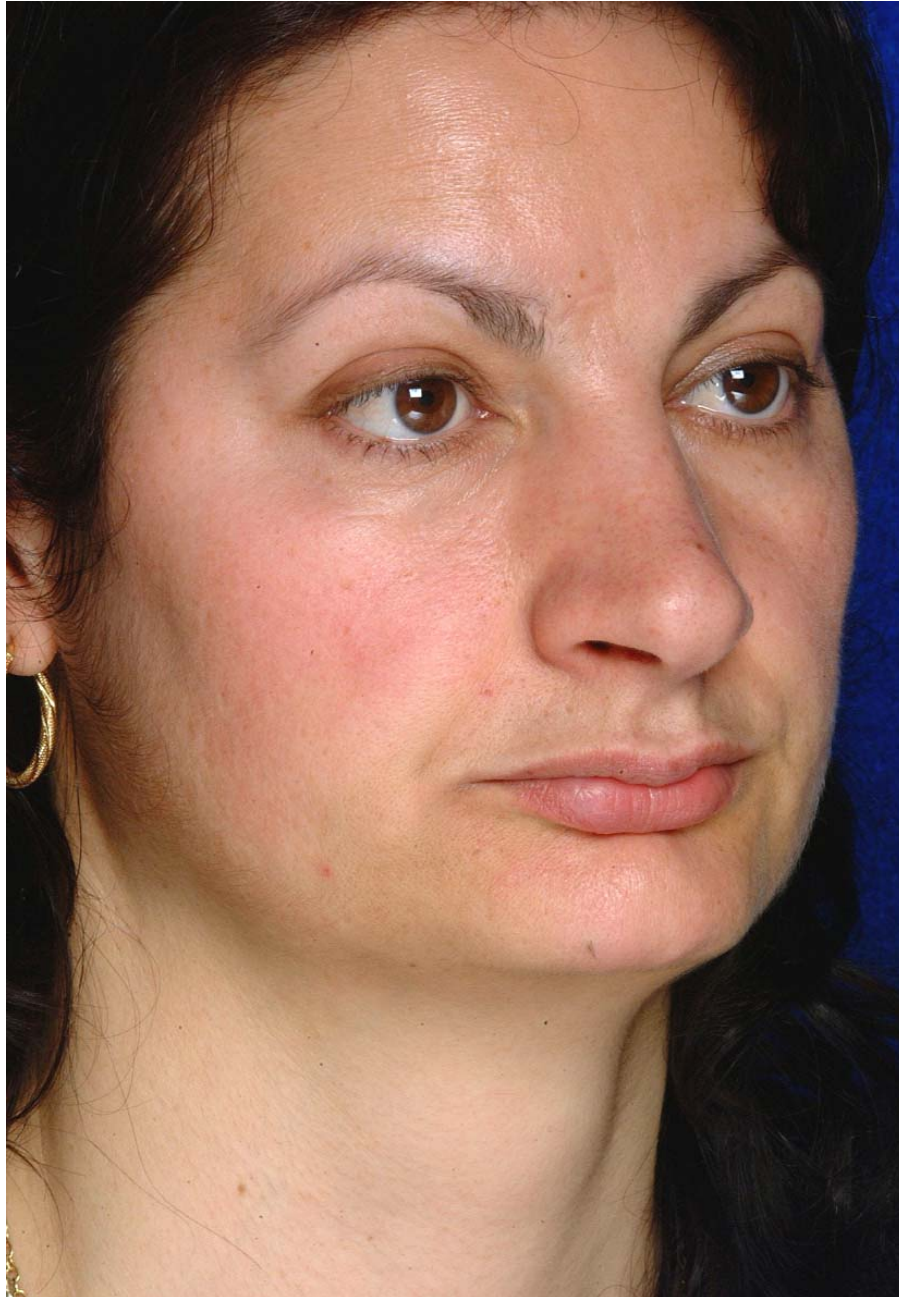

Clinical case n° 5
Fig. 5-04 oblique right view



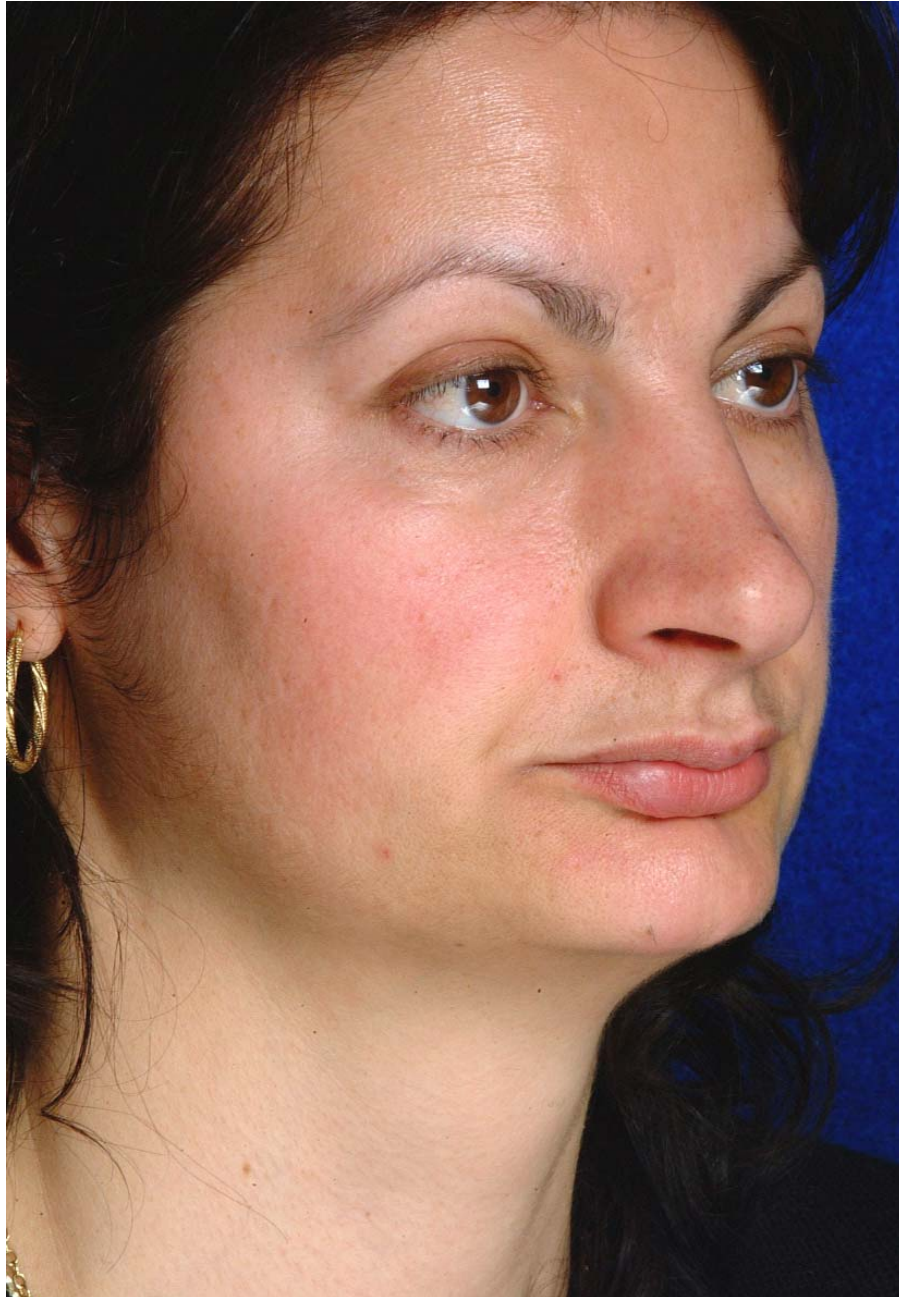

Clinical case n° 5
Fig. 5-05 oblique right view



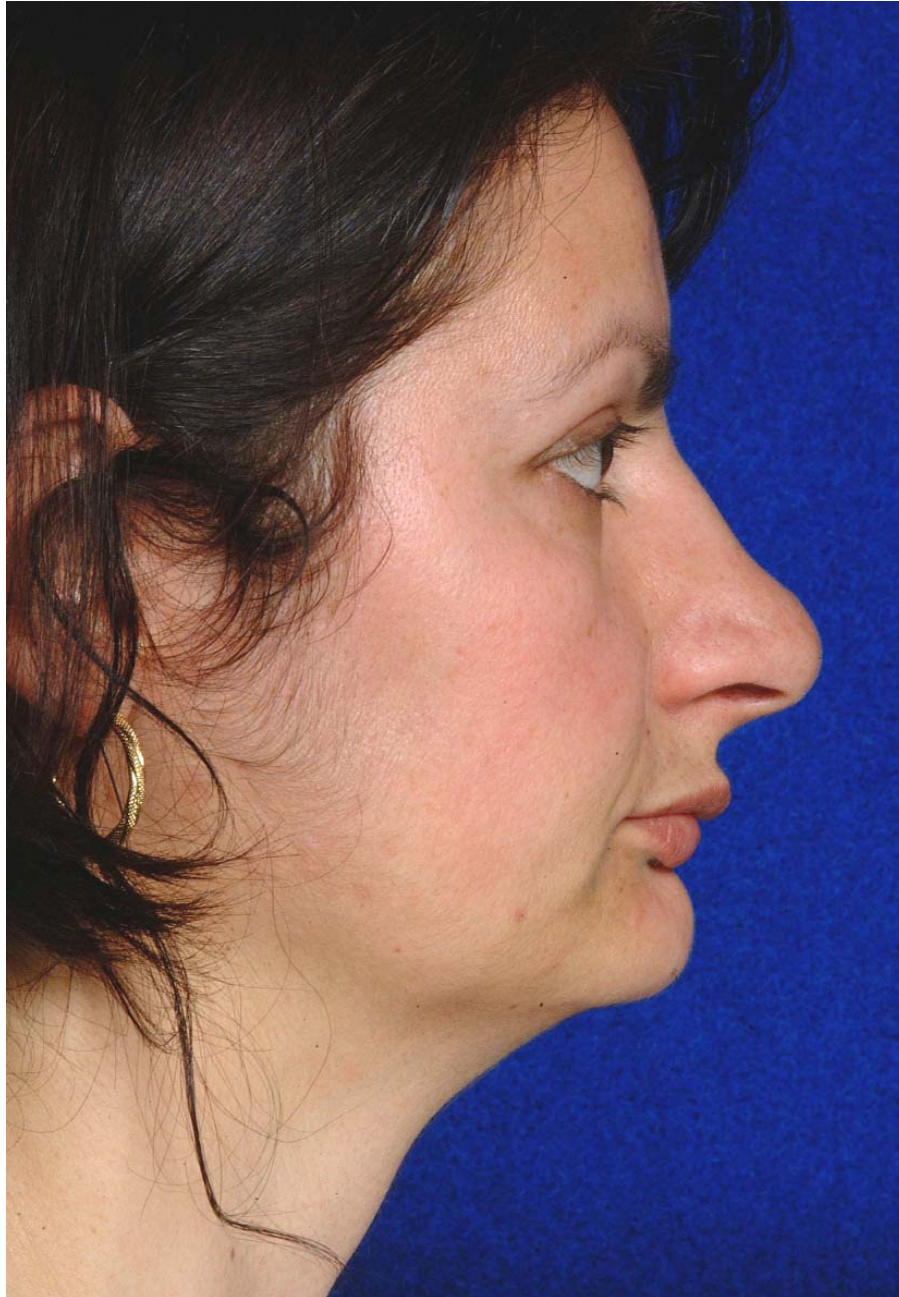

Clinical case n° 5
Fig. 5-06 profile right view



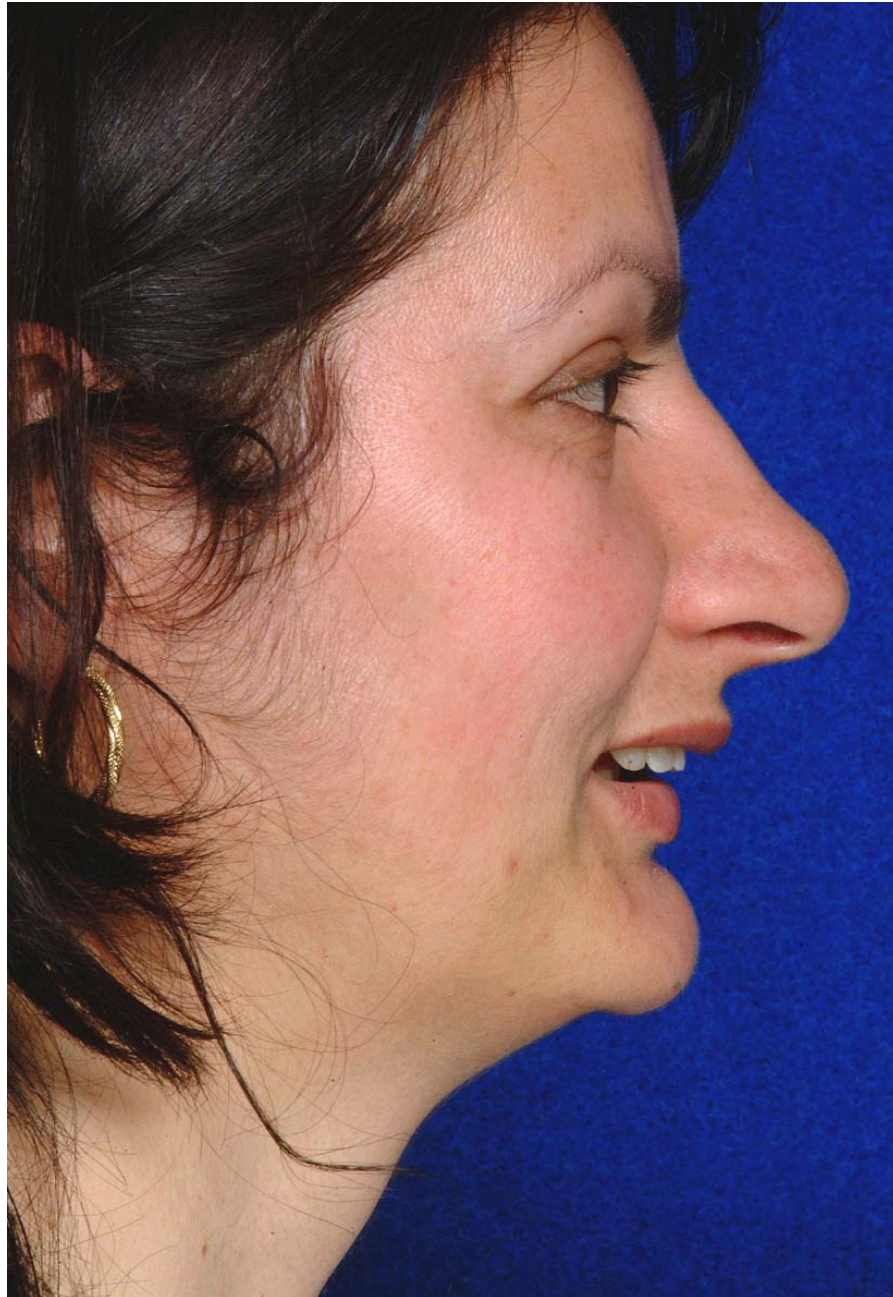

Clinical case n° 5
Fig. 5-07 profile while smiling



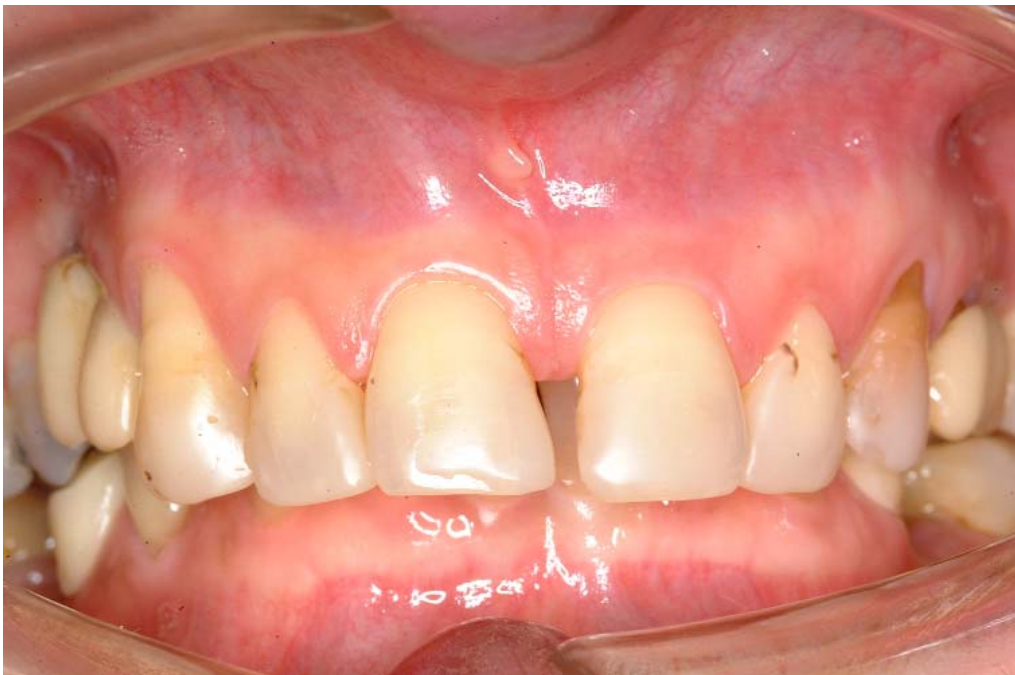

Clinical case n° 5
Fig. 5-08 intraoral